

# The Management and Outcomes of Male Breast Cancer

Ömer Uslukaya<sup>1</sup>, Metehan Gümüş<sup>1</sup>, Hatice Gümüş<sup>2</sup>, Zübeyir Bozdağ<sup>1</sup>, Ahmet Türkoğlu<sup>1</sup> <sup>1</sup>Department of General Surgery, Dicle University School of Medicine, Diyarbakır, Turkey <sup>2</sup>Department of Radiology, Dicle University School of Medicine, Diyarbakır, Turkey

# ABSTRACT

**Objective:** Due to a lack of sufficient data, the treatment protocols for male breast cancer are usually the same as those used for female breast cancer. The aim of the current study was to present our clinical experience with male breast cancer.

**Materials and Methods:** The records of 37 patients who were treated for male breast cancer in our hospital between 2004 and 2014 were reviewed retrospectively. The data of patients were recorded and analyzed.

**Results:** The mean age of the patients was 63.03±12.36 years. Thirty-three patients (89.2%) had invasive ductal carcinoma, two (5.4%) had ductal carcinoma in situ, and two had invasive lobular carcinoma (5.4%). The most common molecular subtype was luminal A (17 cases, 45.9%). Twenty-nine patients with male breast cancer underwent mastectomy and two underwent breast conserving surgery. Axillary lymph node dissection was performed in 25 patients. The most common surgical procedure was modified radical mastectomy. Distant metastases were present in 17 (45.9%) patients. Overall, the 5-year survival was 60%. The 5-year survival was 100% for those with stage 0-I disease, 87% for stage II, and 42% for stage III. The 3-year survival was 14% for stage IV.

**Conclusion:** Patients with male breast cancer presented at an older age, a later stage, and with earlier metastasis. Early metastasis and death increases with increasing stage. Poor prognosis correlates with late admission. Data from different centers should be compiled and reviewed in order to determine a specific treatment protocol for male breast cancer; each paper published reveals new data.

Keywords: Breast cancer, male, diagnosis, disease management

### Introduction

In contrast to female breast cancer (FBC), male breast cancer (MBC) is a rare disease that is not well characterized. MBC accounts for <1% of breast cancer incidence and less than 1% of all male cancer cases (1-4).

MBC can arise from anywhere in breast tissue and can include rare forms, such as invasive papillomas and medullary lesions. Invasive ductal carcinoma accounts for 90% of all MBC cases, and 80% of all FBC cases. Invasive lobular carcinoma (ILC) accounts for 1% of MBC cases; it occurs predominantly in men with Klinefelter syndrome (5, 6). Ductal carcinoma in situ (DCIS) constitutes about 10% of MBC cases (7).

It has been reported that there are significant differences between MBC and FBC with respect to the expression of a variety of biologic factors, including estrogen receptor (ER), progesterone receptor (PR), and human epidermal growth factor receptor 2 (HER2) (8). MBC tumors tend to express estrogen receptor (ER) and progesterone receptor (PR) at higher levels than do FBC tumors. In addition, MBC tumors have different cellular origins and are affected differently by various environmental risk factors. Further, patients with MBC have a lower overall-survival rate (9, 10).

Due to the lack of sufficient data in males, treatment regimens for MBC are based on the assumption that MBC is very similar to FBC; therefore, the prognostic features and therapeutic aims of FBC are extrapolated to MBC. Although there are similarities between MBC and FBC, there is also mounting evidence that they are quite different biologically. There is little proof that the prognostic features found in FBC are also valid for MBC (11-13).

Address for Correspondence : Ömer Uslukaya, e-mail: druslukaya@gmail.com In the current study, we aimed to present our clinical experience with MBC in order to expand the data pool such that specific management protocols can be developed for MBC; therefore, we will no longer have to depend on management protocols intended for patients with FBC.

# Materials and Methods

A total of 41 patients with MBC were admitted to the Oncology Department of our Hospital between 2004 and 2014. Thirty-seven patients were included in the study; 4 were excluded because their data were missing. All procedures adhered to the ethical principles of the Helsinki Declaration. The demographic characteristics, symptoms, treatment methods, stage, tumor histopathologic features, tumor size, and lymph node status for each patient were retrospectively recorded from the hospital database. Tumor size was recorded as the greatest dimension of the tumor. Immunohistochemical staining was used to classify the breast cancer cases into four different subtypes as follows: luminal A, luminal B, HER2-overexpressing, and triple-negative.

### Statistical analysis

Survival rates were estimated using life-table method in SPSS version 18 (SPSS Inc.; Chicago, IL, USA).

# Results

We retrospectively reviewed the medical records of 37 patients with MBC between 2004 and 2014. Of the 37 patients, 21 (57%) had left breast cancer and 16 (43%) had right breast cancer. The mean age of the patients was 63.03±12.36 years (range, 32-79 years). All patients presented with a palpable mass. Associated findings included axillary lymphadenopathy (1 patient) and skin involvement (7 patients, 3 of which had ulcerated skin lesion). Thirty-three (89.2%) patients had invasive ductal carcinoma, of which three were mucinous subtype. Two patients (5.4%) had DCIS and 2 (5.4%) had invasive lobular carcinoma. The general characteristics of the patients are summarized in Table 1.

The mean tumor size was  $35.5\pm16.2$  mm, the mean metastatic lymph node was 3.5 (range, 0-22), the mean number of totally removed lymph nodes (TLN) was 16.4 (range, 3-31), and the mean follow-up period was 40.6 months (range, 9-123 months).

While ER was positive in 31 (83.8%) cases, PR was positive in 30 (81.1%) cases. HER2 analysis results were available in 33 (89.2%) cases; 20 of these were negative (54.1%), 13 were positive (35.1%), and 4 were unknown (10.8%). There were 17 (45.9%) cases with luminal A molecular subtype, 12 (32.4%) with luminal B, 3 (8.1%) with triple-negative, 1 (2.7%) with HER-2-overexpressing subtypes, and there were 4 (10.8%) cases where the molecular subtypes were not defined. Seven patients underwent sentinel lymph node biopsy (SLNB). Four of these patients were node negative at histopathologic assessment and 3 were positive. The 3 patients who were node positive underwent axillary dissection. Twenty-five patients underwent axillary lymph node dissection (ALND), six of which had no metastatic lymph node. Eight patients did not undergo any axillary procedure; 5 were inoperable, 1 underwent salvage mastectomy, 1 underwent BCS for DCIS, and 1 refused surgery. The most common surgical procedure was MRM (24 patients, 64.9%). The treatment options are summarized in Table 2.

166 Distant metastases were present in 17 (45.9%) of the 37 patients with MBC. The most frequent involvements were bone (n=12; 70.6\%),

# Table 1. Histopathologic characteristics of the patients with MBC

	n	%
Histopathologic type		
Invasive ductal carcinoma	33	89.2
Invasive lobular carcinoma	2	5.4
DCIS	2	5.4
ER status		
Positive	31	83.8
Negative	6	16.2
PR status		
Positive	30	81.1
Negative	7	18.9
Her-2 status		
Positive	13	35.1
Negative	20	54.1
Unknown	4	10.8
Molecular type		
Luminal A	17	45.9
Luminal B	12	32.4
Triple-negative	3	8.1
Her-2 overexpressing	1	2.7
Unknown	4	10.8

ER: estrogen receptor; PR: progesterone receptor; DCIS: ductal carcinoma in situ; MBC: male breast cancer

lung (n=6; 35.3%), cranial field (n=3; 17.6%), brain (n=2; 11.8%), liver (n=2; 11.8%), pleura (n=1; 5.9%), and mesenteric (n=1; 5.9%).

The 5-year survival was 100% for stage 0-I disease, 87% for stage II, and 42% for stage III. Three-year survival was 14% for stage IV. Early metastasis and death increases as the stage of MBC increases.

# **Discussion and Conclusion**

Male breast cancer has been reported between the ages of 5 and 93 years, with a median age of 68 years (14-16). In our current study, the ages of the patients with MBC ranged between 32 and 79 years (mean age: 63 years).

MBC usually presents as a painless subareolar lump that is usually identified by palpation (17-20). Pain is associated with the lump in only 5% of cases (21). Nipple involvement is quite an early event; 9% of cases are reported to have nipple retraction, 6% have discharge, and 6% have ulceration, though ulceration was separate from the nipple in half of these cases (3). In the current study, all of the patients presented with a palpable mass, and the mean tumor size (36 mm) was much larger than that reported in the literature (24 mm) (22). Associated findings included axillary lymphadenopathy in one patient, and skin involvement in seven patients (3 of whom had ulcerated skin lesions). MBC are generally identified in physical examination and usually have associated sonographic and/or mammographic findings. At mammography, microcalcification is more rarely seen in males than in females, and there are typically high-density irregular masses with well-defined

#### Uslukaya et al. Male Breast Cancer

Table 2. General characteristics of the patients with
MBC

	n	%
Site of cancer		10
Left	21	56.8
Right	16	43.2
Stage		
- In situ	2	5.4
I	4	10.8
II	12	32.4
Ш	12	32.4
IV	7	18.9
Treatment		
MRM*	24	64.9
Inoperable	5	13.5
Mastectomy+SLNB	4	10.8
BCS**	1	2.7
BCS+ALND	1	2.7
Salvage mastectomy	1	2.7
Refused surgery	1	2.7
Metastasis		
Absent	20	54.1
Present	17	45.9
Bone	12	70.6
Lung	6	35.3
Cranial Field	3	17.6
Brain	2	11.8
Liver	2	11.8
Pleura	1	5.9
Mesentery	1	5.9
Survey		
Survivor	26	70.3
Dead	11	29.7

SLNB: sentinel lymph node biopsy; MRM: modified radical mastectomy; BCS: breast-conserving surgery; ALND: axillary lymph node dissection; MBC: male breast cancer.

\*Three patients with positive SLNB underwent modified radical mastectomy. \*\*This patient's histopathologic examination revealed DCIS, and therefore, this patient did not undergo axillary intervention.

contours (Figure 1a, b). MBC has similar ultrasound (US) features as in FBC. The margins are angulated, microlobulated, or speculated (Figure 2) (23).

Hormone receptor-positive expression has been reported more commonly among men than women (22). In large studies of MBC, more than 90% of tumors were reported to be positive for estrogen receptor, and 92-96% were positive for progesterone-receptor (24, 25). However, the positivity rates were similar in men when

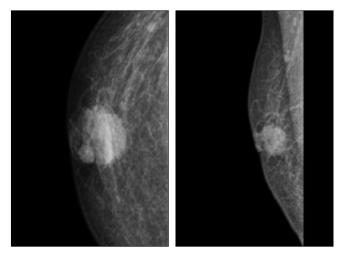

**Figure 1. a, b.** Invasive ductal carcinoma in a man with a palpable mass of the right breast (a, b). Craniocaudal and mediolateral oblique mammograms of the right breast show high density mass with well-defined in the retroareolar region

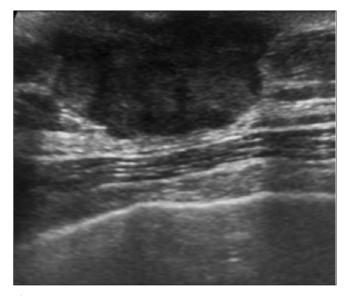

Figure 2. US image shows the hypoechoic mass with irregular margins in the retroareolar region

compared with postmenopausal women (25, 26). Many studies have reported different rates of HER2 overexpression in MBC (27-30). In our study, ER results were positive in 31 (83.8%) cases, PR results were positive in 30 (81.1%) cases, and HER2 results were positive in 13 (35.1%) cases. The literature reveals that luminal A is the most common MBC subtype (1). In the current study, the molecular subtype was luminal A in 17 (46%) cases, luminal B in 12 (32%) cases, triple-negative in 3 cases, and HER-2 overexpressing in 1 case; there were no data regarding molecular subtypes in four cases. The antiestrogen drug, tamoxifen, is usually accepted as the standard of care for hormonal therapy in MBC because it is hormone-receptor positive in about 90% of cases (3). In our study, hormonal therapy was performed in 18 (48.7%) patients. The treatment protocols of chemotherapy and radiotherapy were performed based on the management protocols for FBC.

With regards to invasive carcinomas, female and male tumors are morphologically indistinguishable. A number of studies on MBC frequently reported that the major histologic subtypes were nonlobular breast carcinomas such as ductal carcinoma (92%) (4, 31-33). Despite the absence of mammography screening, the incidence of in situ carcinoma is rising in men (34). DCIS constitutes approximately 5-10% of all male breast carcinomas (22, 34, 35). An especially rare type of MBC is ILC, which constitutes about 1% of all MBC cases. ILC is unusual in men because male breast tissue lacks lobules (36). In the current study, primary mucinous carcinoma was seen in 2 (5.4%) patients, DCIS was seen in 2 (5.4%), and ILC was seen in 2 (5.4%) patients.

Twenty-nine (78.4%) of the patients with MBC in the present study underwent mastectomy, and 2 (5.4%) underwent BCS. Studies published in the 1990s reported that 87% to 100% of males with breast cancer underwent mastectomy, and that only a small subset were treated with a breast-conserving approach (37-39).

Axillary lymph node involvement is the strongest predictor of both metastatic and local recurrence risk; it is present in about 50% MBCs (4, 14, 40). It has been reported that there are more than three nodes involved in approximately 40% of patients with nodal involvement (4, 41). In our study, the mean metastatic lymph node was 3.5 (range, 0-22), and 10 of the patients who underwent ALND did not have lymph node metastasis. Recently, SLNB was used in MBC cases with similarly encouraging results (42). The Memorial Sloan-Kettering Cancer Center recently reviewed their experience, and indicated that 49% of patients with MBC had a positive sentinel lymph node compared with 31% of patients with FBC (43). In the current study, 7 patients underwent SLNB; ALND was performed in 3 of these because they had positive SLNB.

General public awareness regarding MBC is minimal, and this leads to possible delays in diagnosis; therefore, men with breast cancer have a worse prognosis than women with breast cancer because of the extent of the disease at the time of diagnosis. In the literature, more than 40% of patients with MBC present with stage III or IV disease (44, 45). In our study, the overall 5-year survival was 60%. The 5-year survival was 100% for stage 0-I disease, 87% for stage II, and 42% for stage III. Three-year survival was 14% for stage IV. Seven patients initially presented with metastatic disease, and 10 (7 patients who were stage III and 3 patients who were stage II) developed metastatic disease during follow-up.

Databases show that up to 93% of MBC cases are of advanced disease, and that distant metastases are observed in approximately 30% of these patients at the time of diagnosis (19, 46). In the current study, the most frequent involvements were bone (n=12, 70.6%), lung (n=6, 35.3%), cranial field (n=3, 17.6%), brain (n=2, 11.8%), liver (n=2, 11.8%), pleura (n=1, 5.9%), and mesentery (n=1, 5.9%). There are other case series that reported different metastatic sites, among which were bones (48.78%), lungs (29.26%), liver (17.07%), spine (up to 30%), skin, and pleura (19, 46).

One recently published study suggested that they were the first to report brain metastasis in a patient with MBC; to the best of their knowledge, there are no other cases in the literature that prove the existence of brain metastasis from MBC (19). We also found no other reports of brain metastasis due to MBC in the literature. In our study, we reported two brain metastases due to MBC.

Overall prognosis is poor in MBC, but two studies proposed that the prognoses of MBC and FBC appeared similar when adjusted for stage and age (4, 47). Other studies reported that when matched by stage and

age, men with breast cancer appeared to have a comparable or better prognosis than women (48). However, perhaps due to poor awareness of the disease and diagnostic delays, several studies argued that MBC with higher stage tumors and had a poorer overall prognosis (49).

Estimates for overall 5-year survival range between 40-65% (37, 50). The 5-year survival for patients with MBC grouped by stage at presentation are as follows: 75-100% for stage I disease, 50-80% for stage II disease, and 30-60% for stage III disease (50). In the current study, the overall 5-year survival was 60%. The 5-year survival was 100% for stage 0-I disease, 87% for stage II, and 42% for stage III. Three-year survival was 14% for stage IV. Early metastasis and death increases as the stage of MBC increases.

Although it is a rare disease, MBC is accompanied by significant morbidity and mortality. Men generally present with higher stage and older age than females with breast cancer. Early metastasis and mortality rates increase with advanced stages of MBC. Therefore, in order to obtain earlier detection, education of both patients and health care providers is needed to increase awareness of MBC. In our study, we saw patients with MBC who had rare histopathologic types, including ILC and mucinous cancer. In addition, 2 patients had brain metastases. The most widely used surgical procedure was MRM. SLNB can be performed successfully in MBC. More studies from different centers are essential in order to define a specific treatment regimen because the rarity of MBC precludes large clinical trials. Collection of data from different centers will also address essential questions in the treatment of MBC.

Ethics Committee Approval: Ethics committee approval was not received due to the retrospective nature of this study.

Informed Consent: Written informed consent was not received due to the retrospective nature of this study.

Peer-review: Externally peer-reviewed.

Author Contributions: Concept - Ö.U.; Design - M.G.; Supervision - H.G.; Funding - A.T.; Materials - Z.B.; Data Collection and/or Processing - Ö.U.; Analysis and/or Interpretation - Ö.U., M.G.; Literature Review - Ö.U.; Writing - Ö.U., Z.B.; Critical Review - Ö.U.

Conflict of Interest: No conflict of interest was declared by the authors.

Financial Disclosure: The authors declared that this study has received no financial support.

### References

- Kornegoor R, Verschuur-Maes AH, Buerger H, Hogenes MC, de Bruin PC, Oudejans JJ, van der Groep P, Hinrichs B, van Diest PJ. Molecular subtyping of male breast cancer by immunohistochemistry. Mod Pathol 2012; 25:398-404. (PMID: 22056953) [CrossRef]
- Cloyd JM, Hernandez-Boussard T, Wapnir IL. Outcomes of partial mastectomy in male breast cancer patients: analysis of SEER, 1983-2009. Ann Surg Oncol 2013; 20:1545-1550. (PMID: 23460016) [CrossRef]
- Fentiman IS, Fourquet A, Hortobagyi GN. Male breast cancer. Lancet 2006; 367:595-604. (PMID: 23460016) [CrossRef]
- Giordano SH, Cohen DS, Buzdar AU, Perkins G, Hortobagyi GN. Breast carcinoma in men: a population-based study. Cancer 2004; 101:51-57. (PMID: 15221988) [CrossRef]
- Patten DK, Sharifi LK, Fazel M. New approaches in the management of male breast cancer. Clin Breast Cancer 2013; 13:309-314. (PMID: 23845572) [CrossRef]

- Ottini L, Palli D, Rizzo S, Federico M, Bazan V, Russo A. Male breast cancer. Crit Rev Oncol Hematol 2010; 73:141-155. (PMID: 19427229) [CrossRef]
- Hittmair AP, Lininger RA, Tavassoli FA. Ductal carcinoma in situ (DCIS) in the male breast: a morphologic study of 84 cases of pure DCIS and 30 cases of DCIS associated with invasive carcinoma--a preliminary report. Cancer 1998; 83:2139-2149. (PMID: 9827718) [CrossRef]
- Burga AM, Fadare O, Lininger RA, Tavassoli FA. Invasive carcinomas of the male breast: a morphologic study of the distribution of histologic subtypes and metastatic patterns in 778 cases. Virchows Arch Int J Pathol 2006; 449:507-512. (PMID: 17058095) [CrossRef]
- Anderson WF, Althuis MD, Brinton LA, Devesa SS. Is male breast cancer similar or different than female breast cancer? Breast Cancer Res Treat 2004; 83:77-86. (PMID: 14997057) [CrossRef]
- Donegan WL, Redlich PN. Breast cancer in men. Surg Clin North Am 1996; 76:343-363. (PMID: 8610268) [CrossRef]
- Lacle MM, van Diest PJ, Goldschmeding R, van der Wall E, Nguyen TQ. Expression of connective tissue growth factor in male breast cancer: clinicopathologic correlations and prognostic value. PLoS One 2015; 10:e0118957. (PMID: 25738829) [CrossRef]
- Shaaban AM, Ball GR, Brannan RA, Cserni G, Di Benedetto A, Dent J, Fulford L, Honarpisheh H, Jordan L, Jones JL, Kanthan R, Maraqa L, Litwiniuk M, Mottolese M, Pollock S, Provenzano E, Quinlan PR, Reall G, Shousha S, Stephens M, Verghese ET, Walker RA, Hanby AM, Speirs V. A comparative biomarker study of 514 matched cases of male and female breast cancer reveals gender-specific biological differences. Breast Cancer Res Treat 2012; 133:949-958. (PMID: 22094935) [CrossRef]
- Kornegoor R, Moelans CB, Verschuur-Maes AH, Hogenes MCh, de Bruin PC, Oudejans JJ, van Diest PJ. Promoter hypermethylation in male breast cancer: analysis by multiplex ligation-dependent probe amplification. Breast Cancer Res 2012; 14:R101. (PMID: 22765268) [CrossRef]
- Nahleh ZA, Srikantiah R, Safa M, Jazieh A-R, Muhleman A, Komrokji R. Male breast cancer in the veterans affairs population: a comparative analysis. Cancer 2007; 109:1471-1477. (PMID: 17342768) [CrossRef]
- Ewertz M, Holmberg L, Karjalainen S, Tretli S, Adami HO. Incidence of male breast cancer in Scandinavia, 1943-1982. Int J Cancer 1989; 43:27-31. (PMID: 2910829) [CrossRef]
- Giordano SH, Buzdar AU, Hortobagyi GN. Breast cancer in men. Ann. Intern Med 2002; 137:678-687. (PMID: 12379069) [CrossRef]
- Ruddy KJ, Winer EP. Male breast cancer: risk factors, biology, diagnosis, treatment, and survivorship. Ann Oncol 2013; 24:1434-1443.( PMID: 23425944) [CrossRef]
- Ngoo KS, Rohaizak M, Naqiyah I, Shahrun Niza AS. Male breast cancer: experience from a Malaysian tertiary centre. Singapore Med J 2009; 50:519-521. (PMID: 19495524)
- Bourhafour M, Belbaraka R, Souadka A, M'rabti H, Tijami F, Errihani H. Male breast cancer: a report of 127 cases at a Moroccan institution. BMC Res Notes 2011; 4:219. (PMID: 21714875) [CrossRef]
- Sandler B, Carman C, Perry RR. Cancer of the male breast. Am Surg 1994; 60:816-820. (PMID: 7978672)
- Yap HY, Tashima CK, Blumenschein GR, Eckles NE. Male breast cancer: a natural history study. Cancer 1979; 44:748-754. (PMID: 476581) [CrossRef]
- Korde LA, Zujewski JA, Kamin L, Giordano S, Domchek S, Anderson WF, Bartlett JM, Gelmon K, Nahleh Z, Bergh J, Cutuli B, Pruneri G, McCaskill-Stevens W, Gralow J, Hortobagyi G, Cardoso F. Multidisciplinary meeting on male breast cancer: summary and research recommendations. J Clin Oncol 2010; 28:2114-2122. (PMID: 20308661) [CrossRef]
- Chen L, Chantra PK, Larsen LH, Barton P, Rohitopakarn M, Zhu EQ, Bassett LW. Imaging characteristics of malignant lesions of the male breast. Radiographics 2006; 26:993-1006. (PMID: 16844928) [CrossRef]
- Rayson D, Erlichman C, Suman VJ, Roche PC, Wold LE, Ingle JN, Donohue JH. Molecular markers in male breast carcinoma. Cancer 1998; 83: 1947-1955. (PMID: 9806653) [CrossRef]

- Meijer-van Gelder ME, Look MP, Bolt-de Vries J, Peters HA, Klijn JG, Foekens JA. Clinical relevance of biologic factors in male breast cancer. Breast Cancer Res Treat 2001; 68: 249-260. (PMID: 11727961) [CrossRef]
- Muñoz de Toro MM, Maffini MV, Kass L, Luque EH. Proliferative activity and steroid hormone receptor status in male breast carcinoma. J Steroid Biochem Mol Biol 1998; 67: 333-339. (PMID: 9883990) [CrossRef]
- Arslan UY, Oksüzoğlu B, Ozdemir N, Aksoy S, Alkış N, Gök A, Kaplan MA, Gümüş M, Berk V, Uncu D, Baykara M, Colak D, Uyetürk U, Türker I, Işıkdoğan A. Outcome of non-metastatic male breast cancer: 118 patients. Med Oncol 2012; 29:554-560. (PMID: 21573973) [CrossRef]
- Fox SB, Rogers S, Day CA, Underwood JC. Oestrogen receptor and epidermal growth factor receptor expression in male breast carcinoma. J Pathol 1992; 166:13-18. (PMID: 1538271) [CrossRef]
- Moore J, Friedman MI, Gansler T, Gramlich TL, Derose PB, Hunt D, Cohen C. Prognostic indicators in male breast carcinoma. Breast J 1998l; 4:261-269. (PMID: 21223446) [CrossRef]
- Leach IH, Ellis IO, Elston CW. c-erb-B-2 expression in male breast carcinoma. J Clin Pathol 1992; 45: 942. (PMID: 1430274) [CrossRef]
- De Perrot M, Deléaval J, Robert J, Spiliopoulos A. Thirty-year experience of surgery for breast carcinoma in men. Eur J Surg Acta Chir 2000; 166:929-931. (PMID: 11152252) [CrossRef]
- Rudan I, Rudan N, Basić N, Basić V, Rudan D. Differences between male and female breast cancer. II. Clinicopathologic features. Acta Med Croatica 1997; 51:129-133. (PMID: 9248109)
- Anderson WF, Devesa SS. In situ male breast carcinoma in the Surveillance, Epidemiology, and End Results database of the National Cancer Institute. Cancer 2005; 104:1733-1741. (16138363)
- Gunaydin G, Altundag K. Ductal carcinoma in situ and bilateral atypical ductal hyperplasia in a 23-year-old man with gynecomastia. Am Surg 2011; 77:1272-1273. (PMID: 21944642)
- Hill TD, Khamis HJ, Tyczynski JE, Berkel HJ. Comparison of male and female breast cancer incidence trends, tumor characteristics, and survival. Ann Epidemiol 2005; 15:773-780. (PMID: 16257362) [CrossRef]
- Moten A, Obirieze A, Wilson LL. Characterizing lobular carcinoma of the male breast using the SEER database. J Surg Res 2013; 185: e71-76. (PMID: 24071024) [CrossRef]
- Cutuli B, Lacroze M, Dilhuydy JM, Velten M, De Lafontan B, Marchal C, Resbeut M, Graic Y, Campana F, Moncho-Bernier V. Male breast cancer: results of the treatments and prognostic factors in 397 cases. Eur J Cancer 1995; 31A:1960-1964.(PMID: 8562148) [CrossRef]
- Stierer M, Rosen H, Weitensfelder W, Hausmaninger H, Teleky B, Jakesz R, Fruhwirth H, Dünser M, Beller S, Haid A. Male breast cancer: Austrian experience. World J Surg 1995; 19:687-692; discussion 692-693. (PMID: 7571664) [CrossRef]
- Borgen PI, Wong GY, Vlamis V, Potter C, Hoffmann B, Kinne DW, Osborne MP, McKinnon WM. Current management of male breast cancer. A review of 104 cases. Ann Surg 1992; 215:451-457; discussion 457-459. (PMID: 1319699) [CrossRef]
- Crew KD, Neugut AI, Wang X, Jacobson JS, Grann VR, Raptis G, Hershman DL. Racial disparities in treatment and survival of male breast cancer. J Clin Oncol 2007; 25:1089-1098. (PMID: 17369572) [CrossRef]
- Cutuli B. Strategies in treating male breast cancer. Expert Opin Pharmacother. 2007; 8:193-202. (PMID: 17257089) [CrossRef]
- De Cicco C, Baio SM, Veronesi P, Trifirò G, Ciprian A, Vento A, Rososchansky J, Viale G, Paganelli G. Sentinel node biopsy in male breast cancer. Nucl Med Commun 2004; 25:139-143. (PMID: 15154702) [CrossRef]
- Flynn LW, Park J, Patil SM, Cody HS, Port ER. Sentinel lymph node biopsy is successful and accurate in male breast carcinoma. J Am Coll Surg 2008; 206:616-621. (PMID: 18387465) [CrossRef]
- Samuelson MH. Breast cancer: not for women only. Lancet 2006; 367(9510): 605. (PMID: 16488804) [CrossRef]

### J Breast Health 2016; 12: 165-70

- Giordano SH. A review of the diagnosis and management of male breast cancer. The Oncologist 2005; 10:471-479. (PMID: 16079314) [CrossRef]
- Ahmed A, Ukwenya Y, Abdullahi A, Muhammad I. Management and outcomes of male breast cancer in zaria, Nigeria Int J Breast Cancer 2012; 2012:845143. (PMID: 22991670)
- Marchal F, Salou M, Marchal C, Lesur A, Desandes E. Men with breast cancer have same disease-specific and event-free survival as women. Ann Surg Oncol 2009; 16:972-978. (PMID: 19184227) [CrossRef]
- 48. Miao H, Verkooijen HM, Chia KS, Bouchardy C, Pukkala E, Larønningen S, Mellemkjær L, Czene K, Hartman M. Incidence and outcome of

male breast cancer: an international population-based study. J Clin Oncol 2011; 29:4381-4386. (PMID: 21969512) [CrossRef]

- Xia LP, Zhou FF, Guo GF, Wang F, Wang X, Yuan ZY, Zhang B. Chinese female breast cancer patients show a better overall survival than their male counterparts. Chin Med J (Engl) 2010; 123:2347-2352. (PMID: 21034547)
- 50. Ribeiro GG, Swindell R, Harris M, Banerjee SS, Cramer A. A review of the management of the male breast carcinoma based on an analysis of 420 treated cases. The Breast 1996; 5:141-146. [CrossRef]